An Alternative Approach to Crestal Sinus Lift Procedure

Dr. Rafael Himmel
Prosthodontist
Tel Aviv, Israel

himmelr@gmail.com

Patient, 58y.o, diabetic A1C~6. Wishes to get implants in his left maxilla

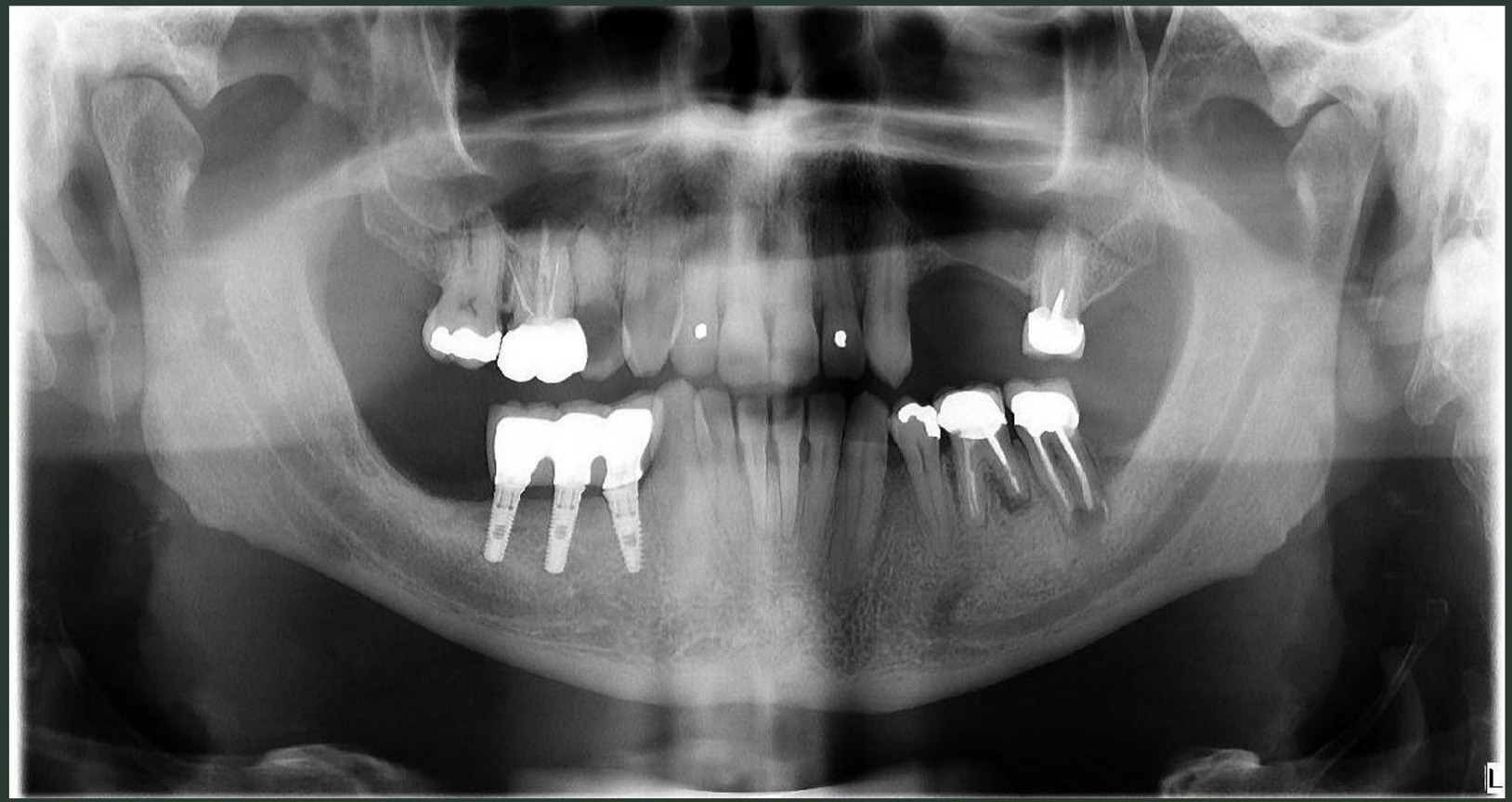

Dr. Rafael Himmel D.M.D, Prosthodontist

CT view:
sinus floor width ~0.3 mm

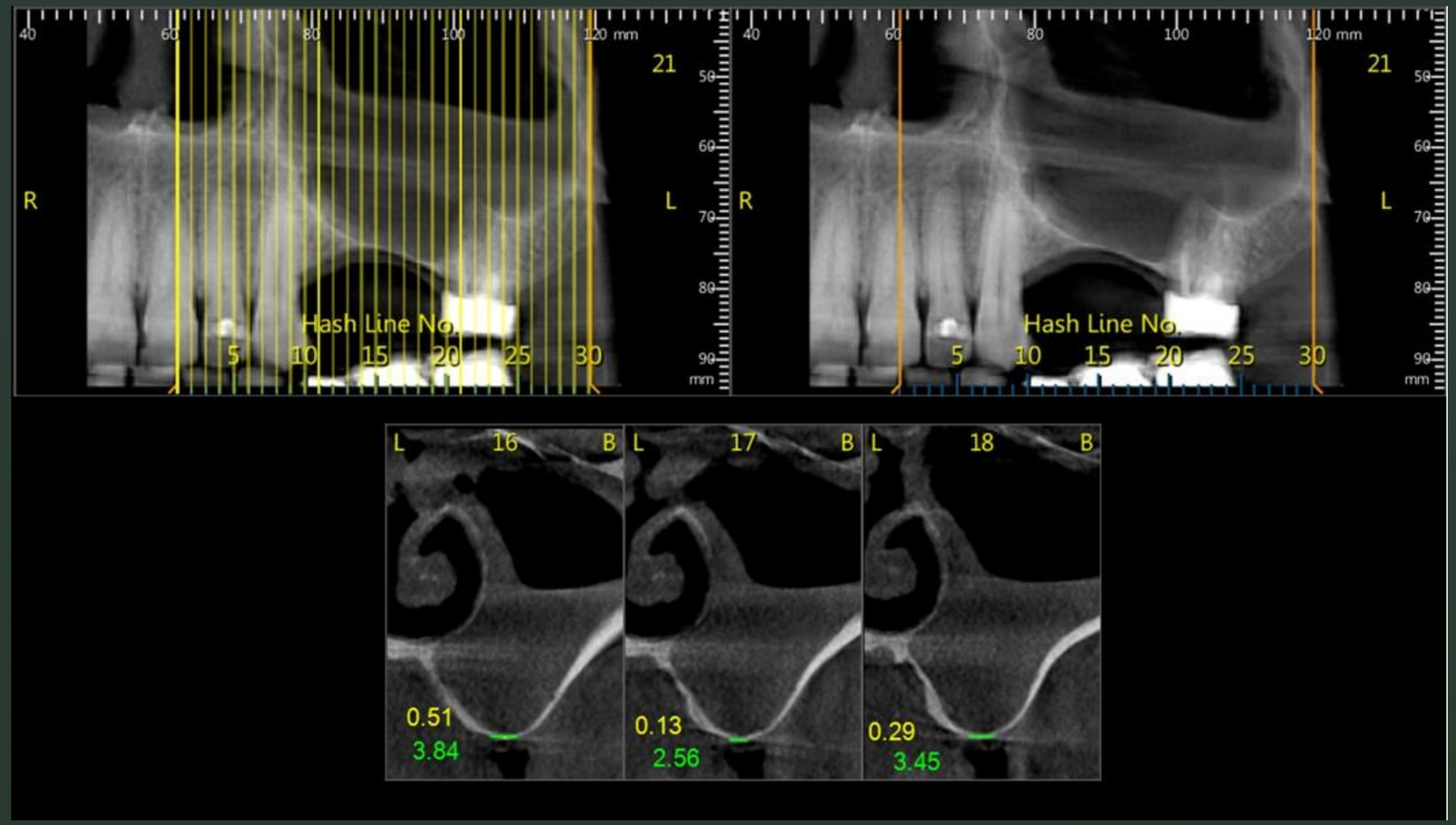

Dr. Rafael Himmel D.M.D, Prosthodontist

2 hours after begin,
sinus floor lifting of 13-14mm horizontally, using water pressure & PRF sticky bone + Placement of 2 implants *in the same session as the sinus elevation*, 3.75mm and 5mm diameter, 10mm length

Dr. Rafael Himmel D.M.D, Prosthodontist

5 months post-op,
Rx: bone ossification and implant osseointegration (implants position remained stable)

Prosthodontic rehabilitation
Note the Attached gingiva around the implants and access to oral hygiene