Video-assisted Right Minithoracotomy Repair Of A Fused-type Bicuspid Aortic Valve With Annuloplasty Ring: First Reported Case

Preoperative Echo



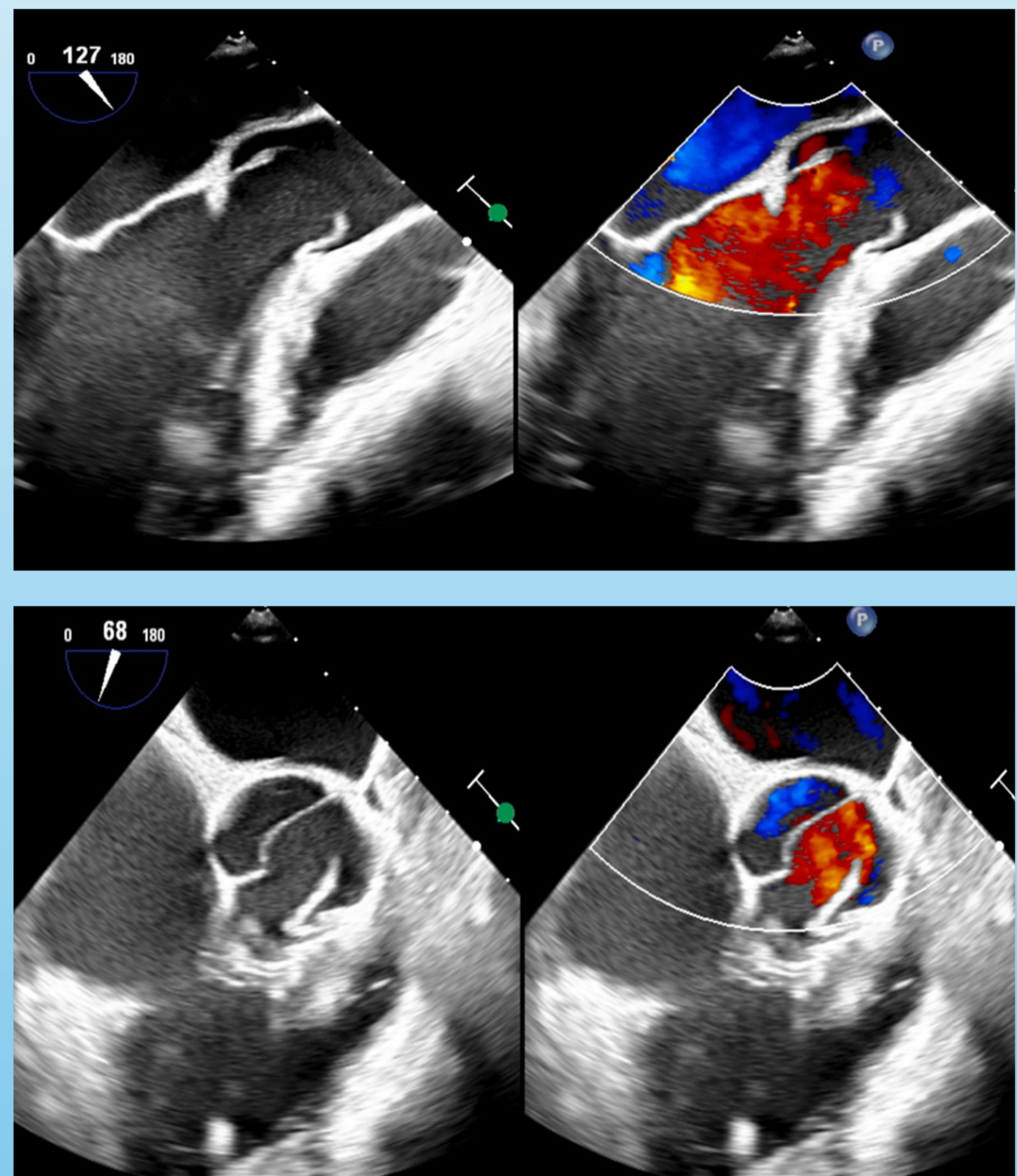

Surgical technique



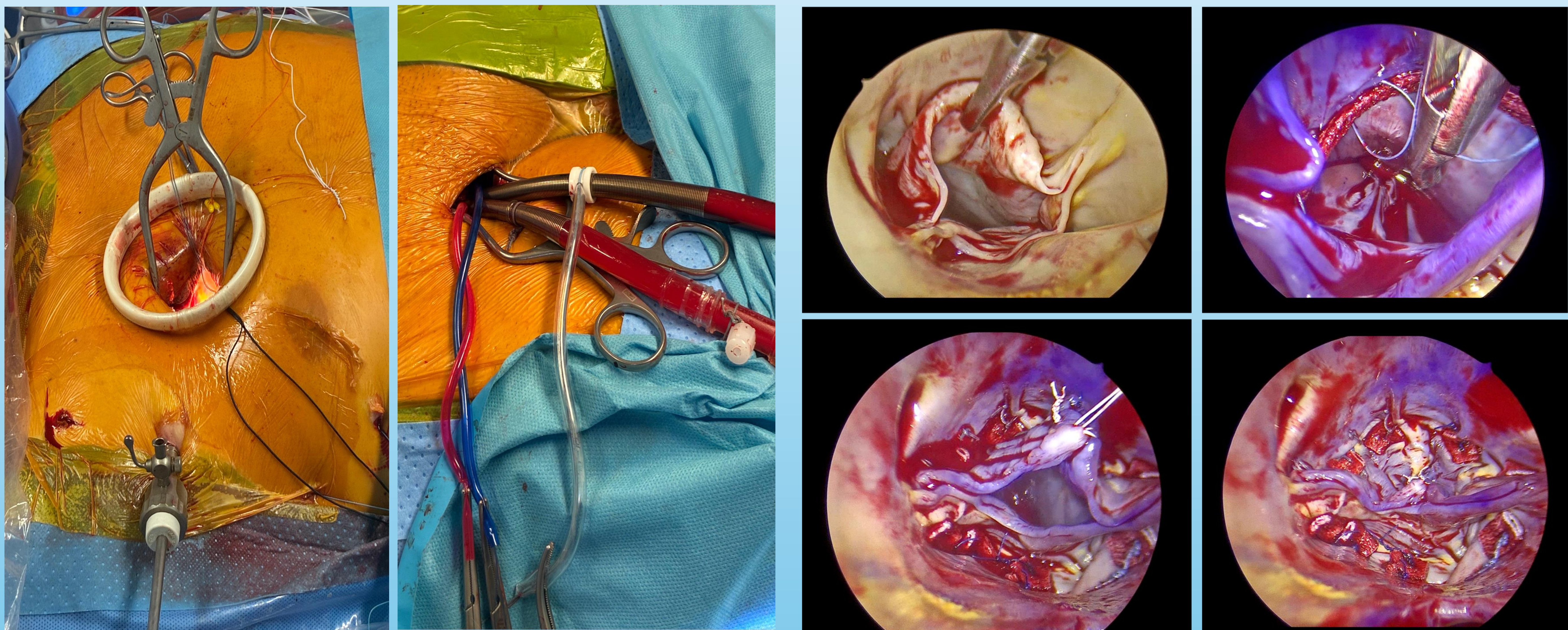

Postoperative Echo



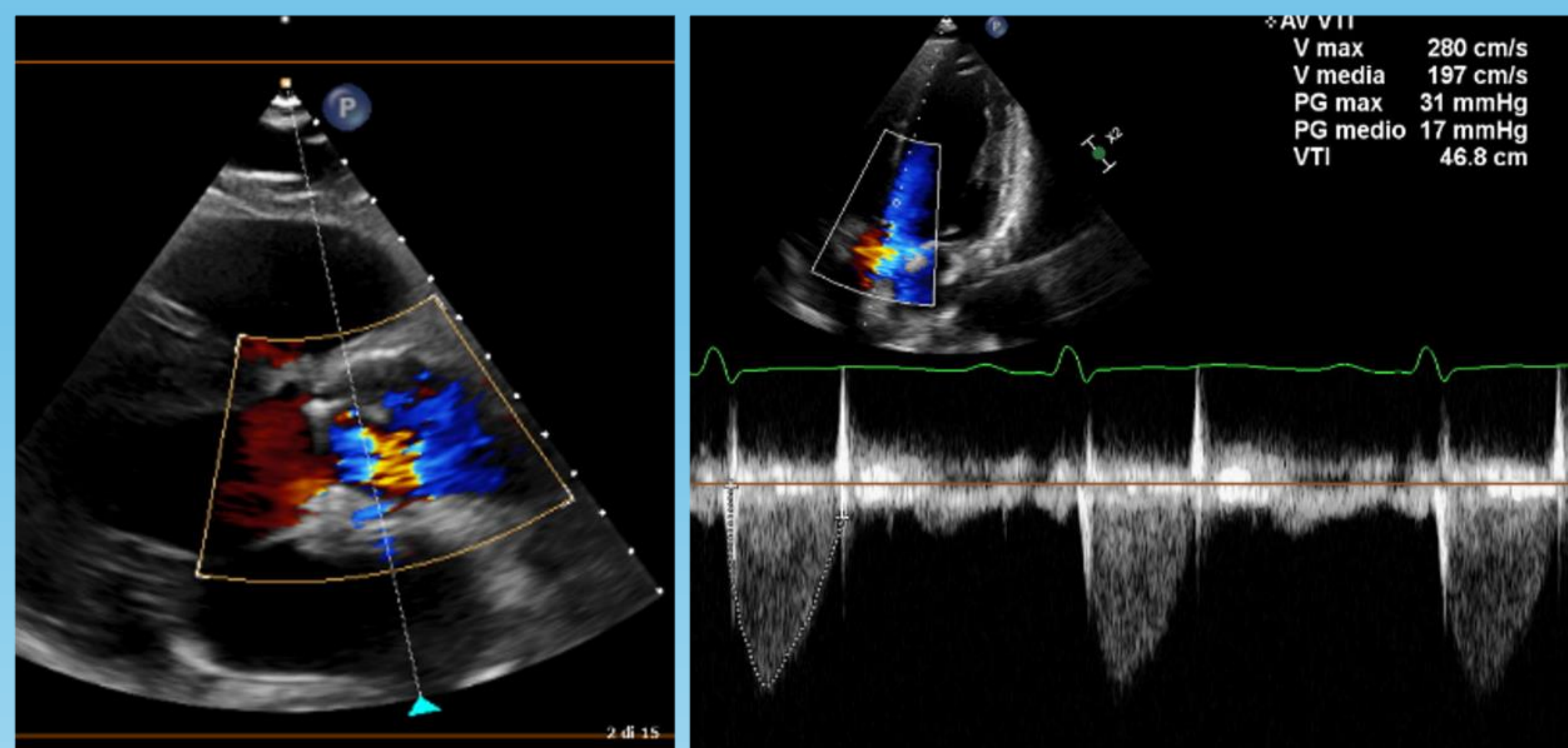

Wound

