Thoracoscopic Mitral Valve Repair + Maze IV Ablation with Radiofrequency Device



2 inches incision in the 4th intercostal space



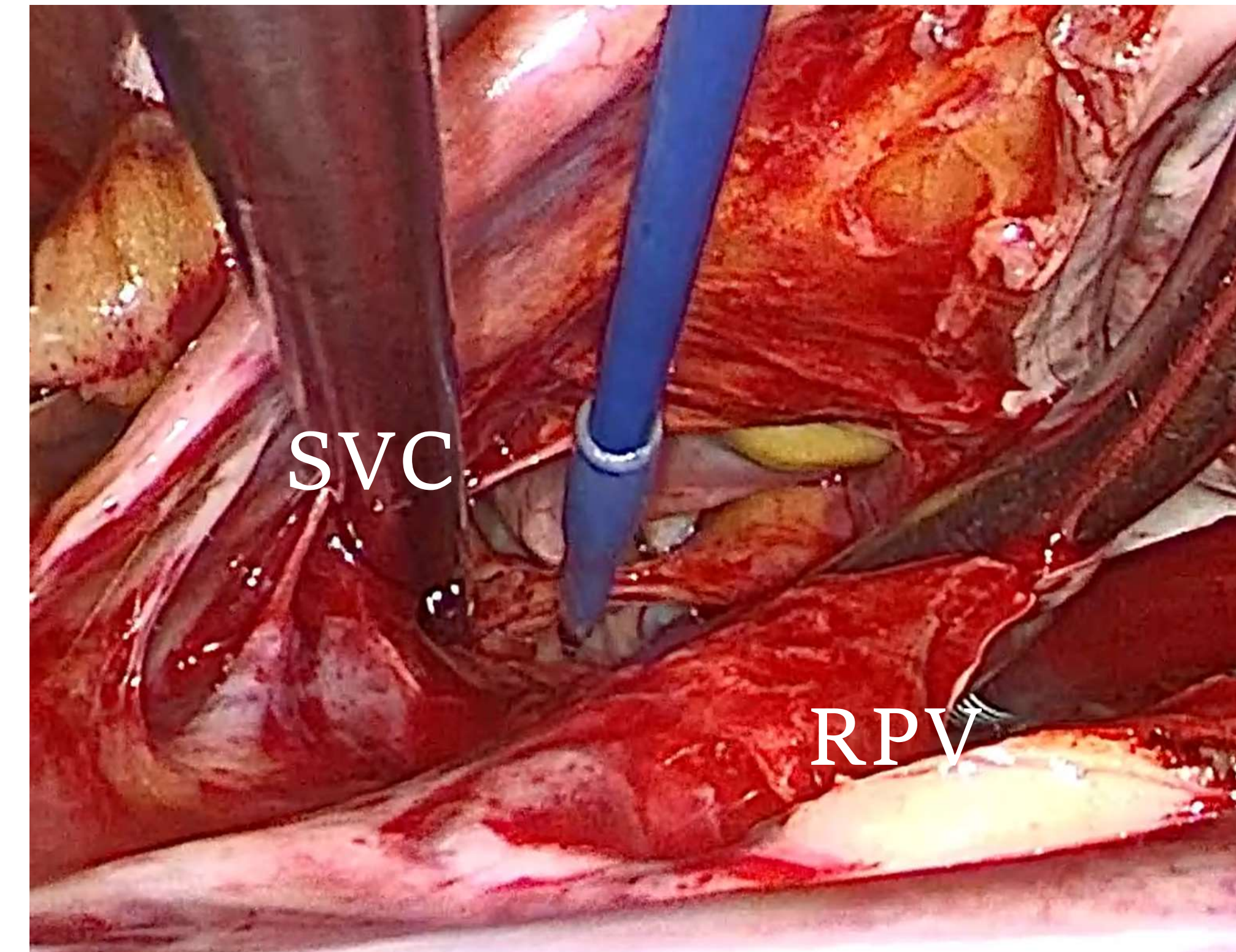

Dissect the space of transverse sinus and free all the visceral layer of pericardium



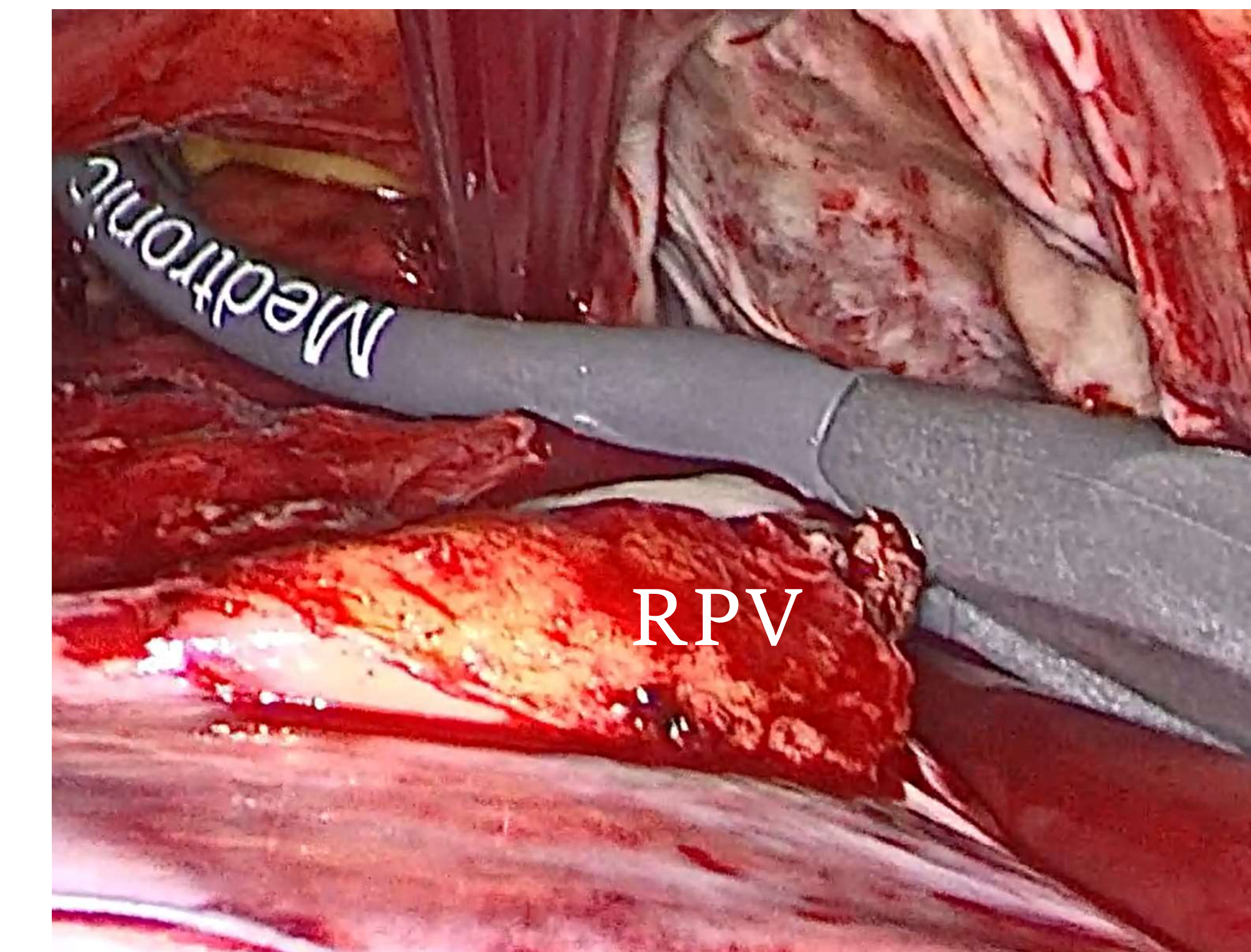

Right pulmonary vein isolation



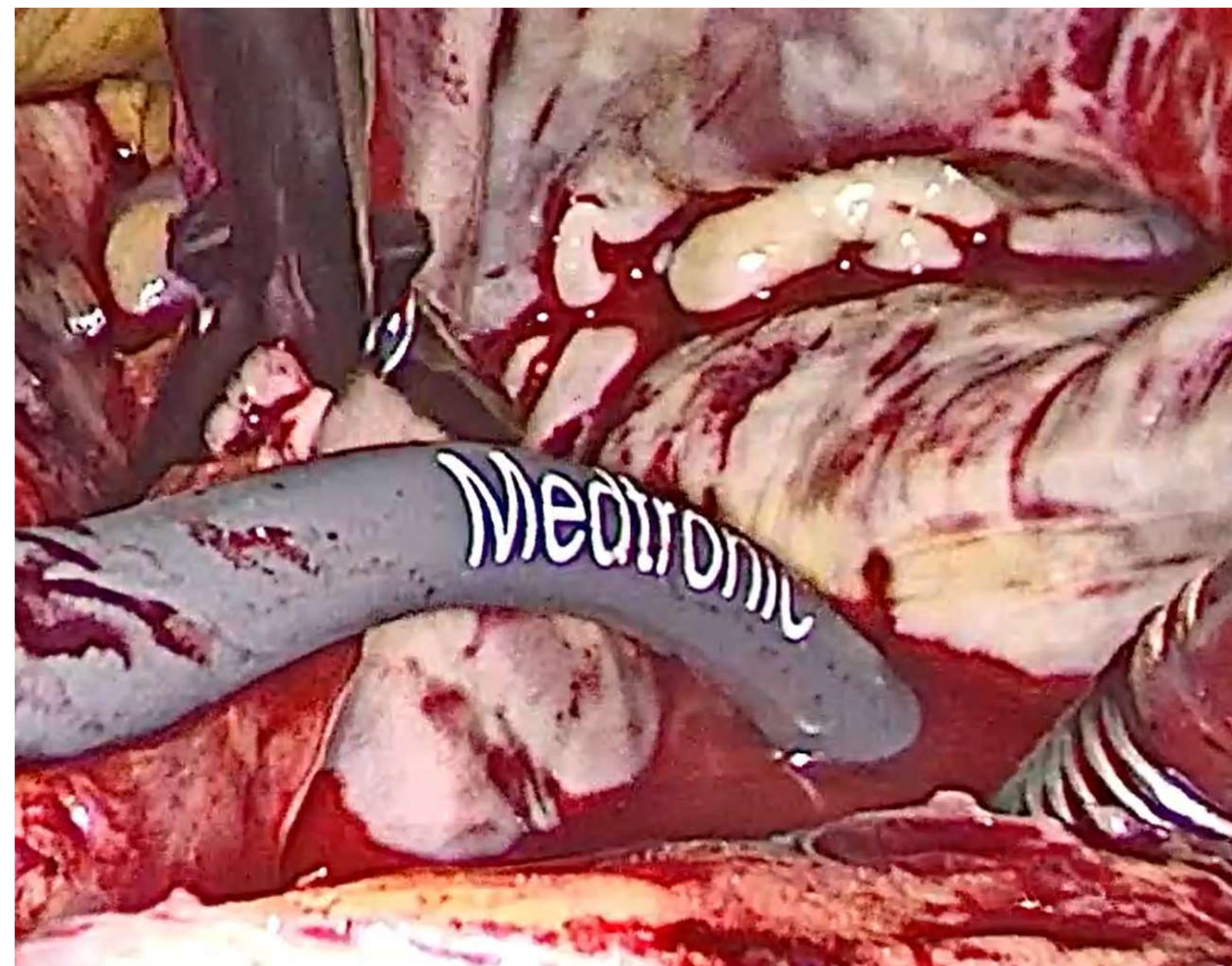

The posterior wall lesion was created via transverse sinus and oblique sinus



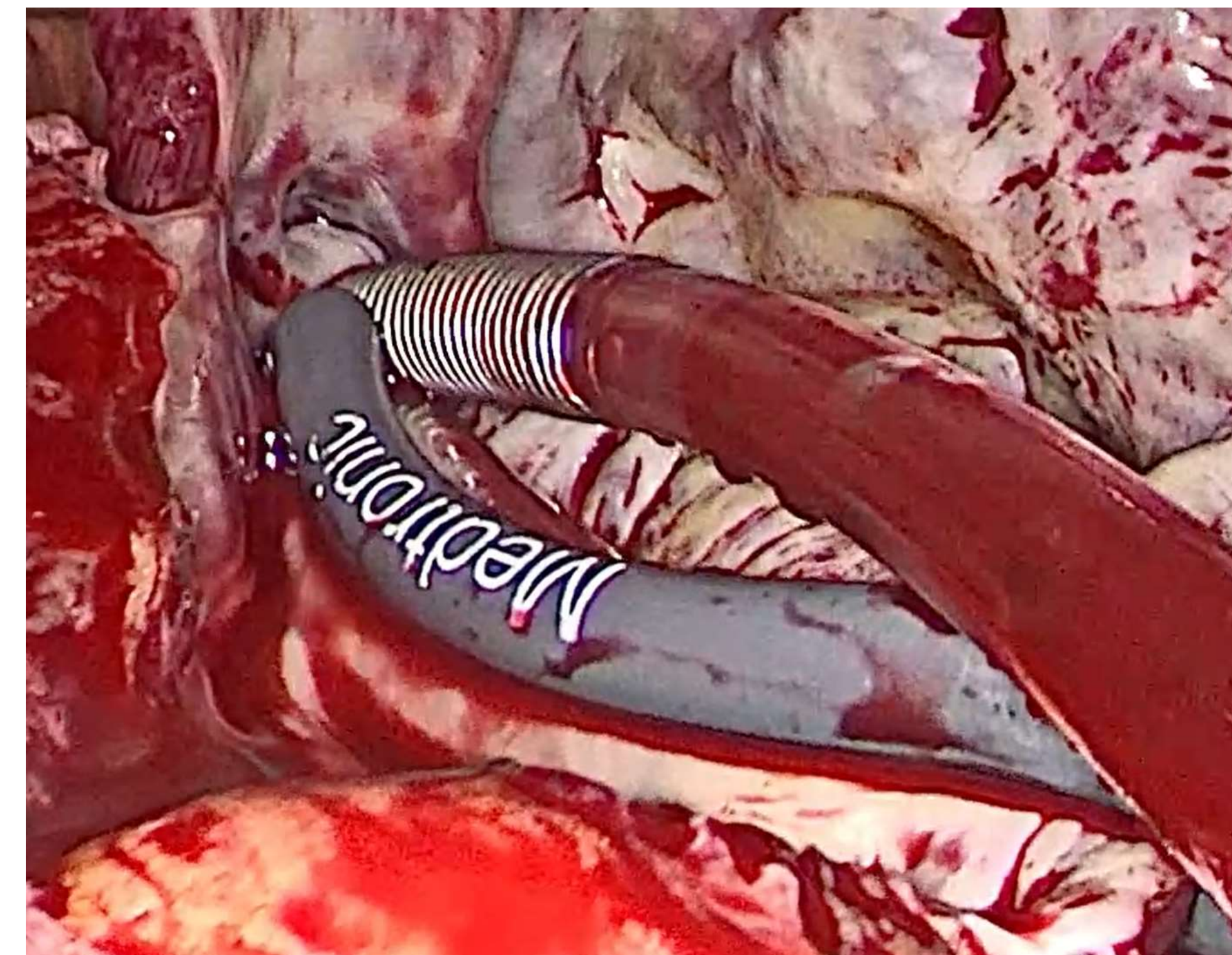

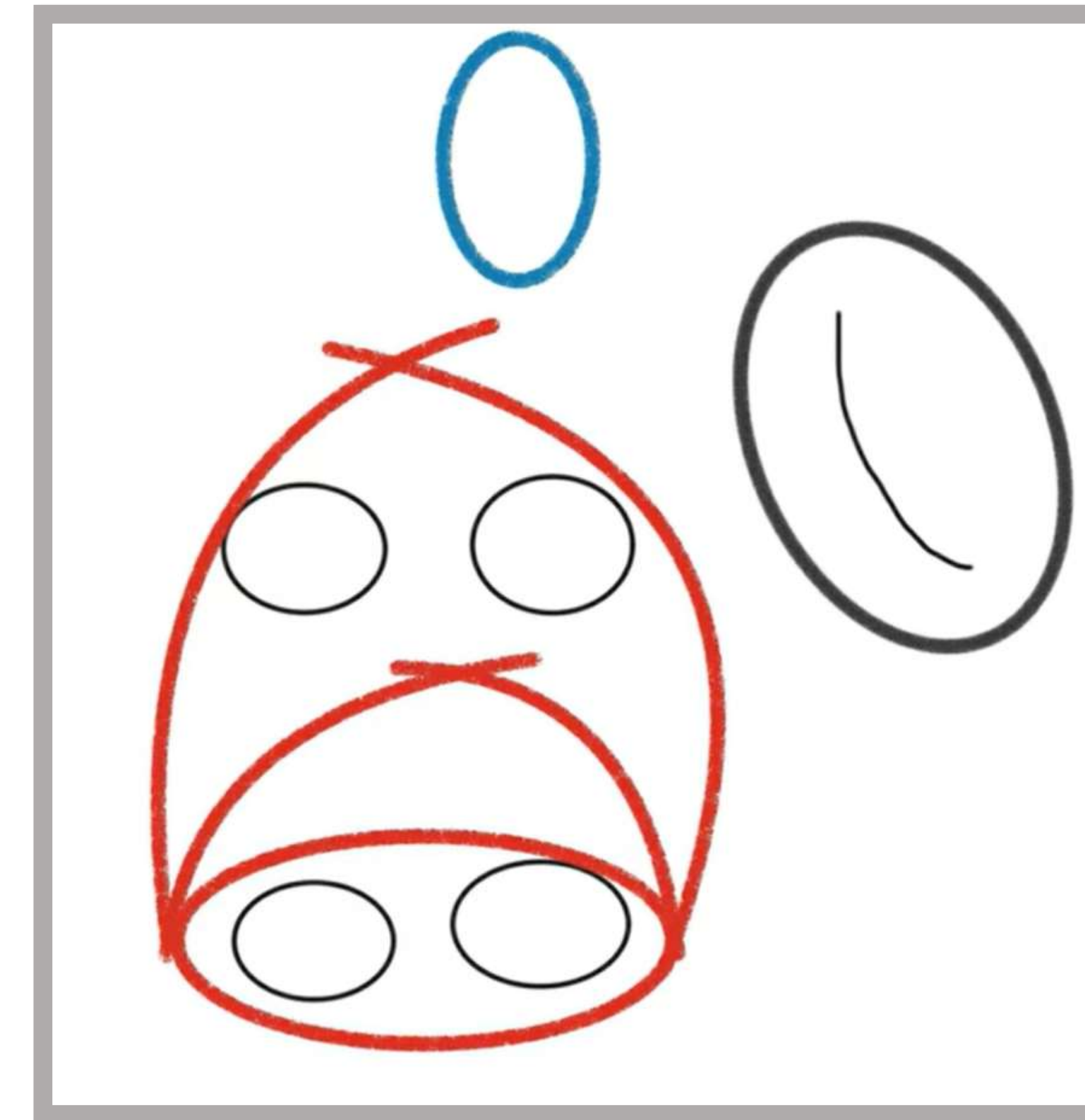

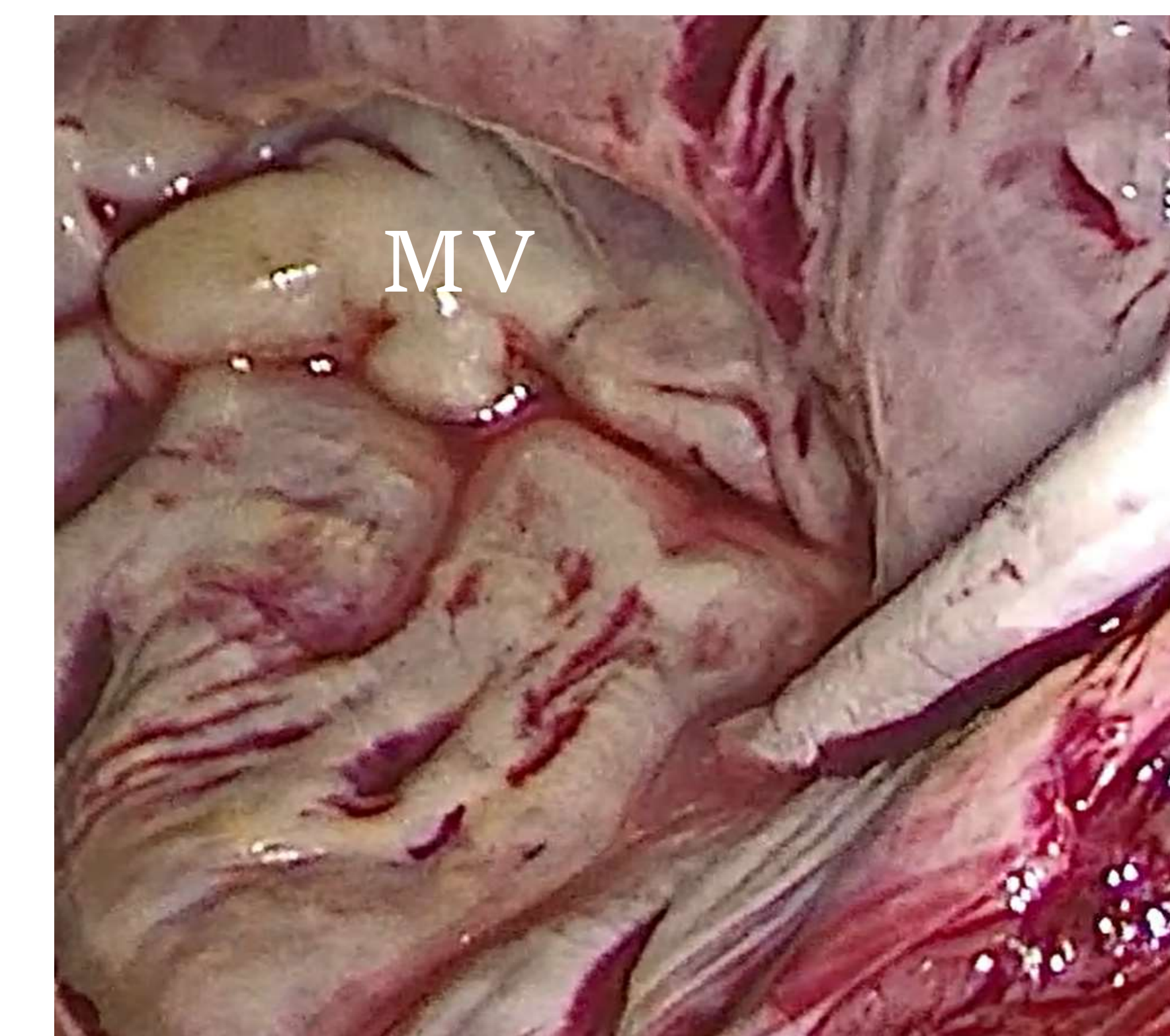

An unipolar ablation pen was used to create other lesion



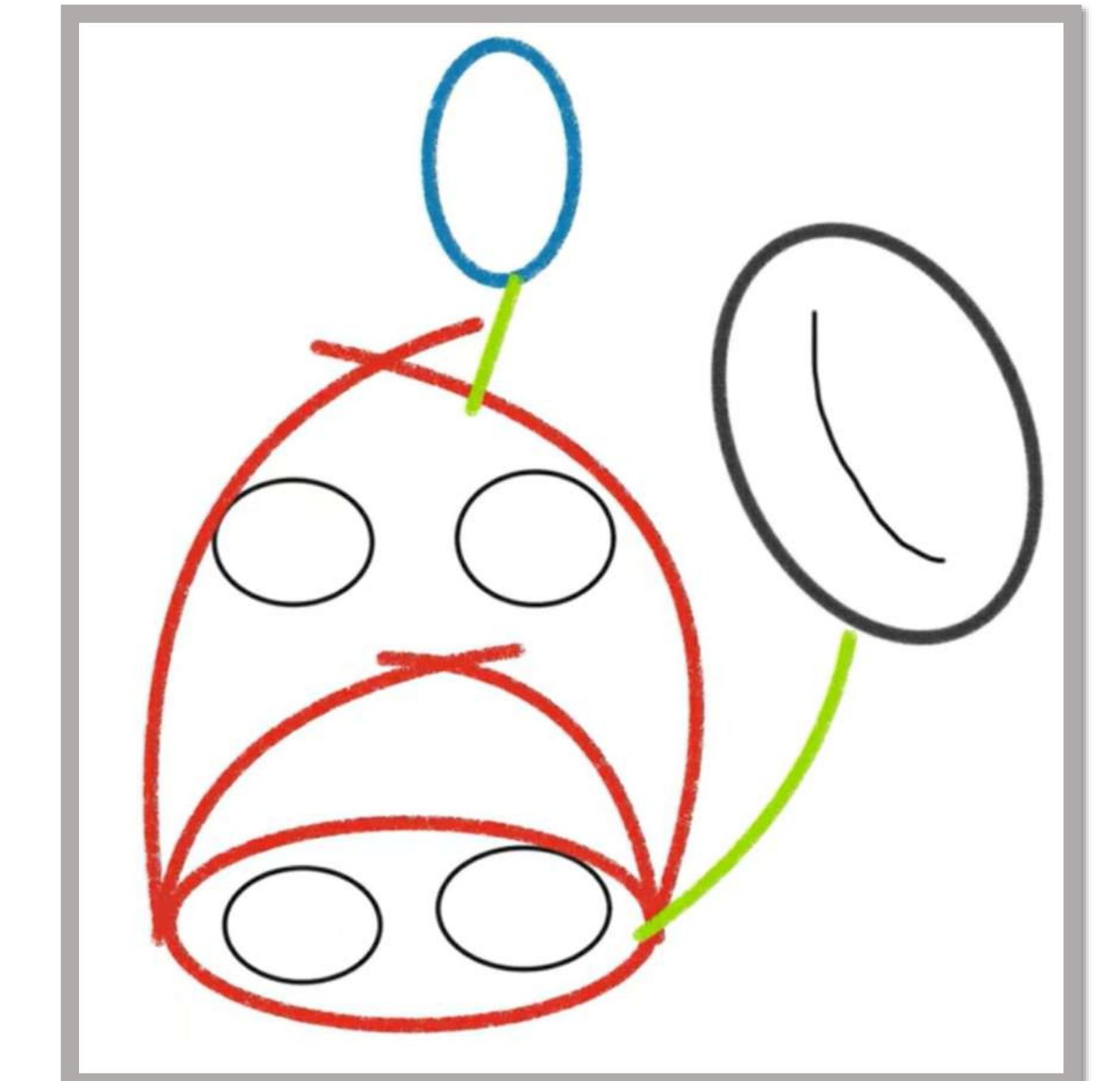

SVC: superior vena cava
RPV: right pulmonary vein
MV: mitral valve

Yongfeng Shao; Jiaxi Gu
Jiangsu Province Hospital
The First Affiliated Hospital of Nanjing Medical University